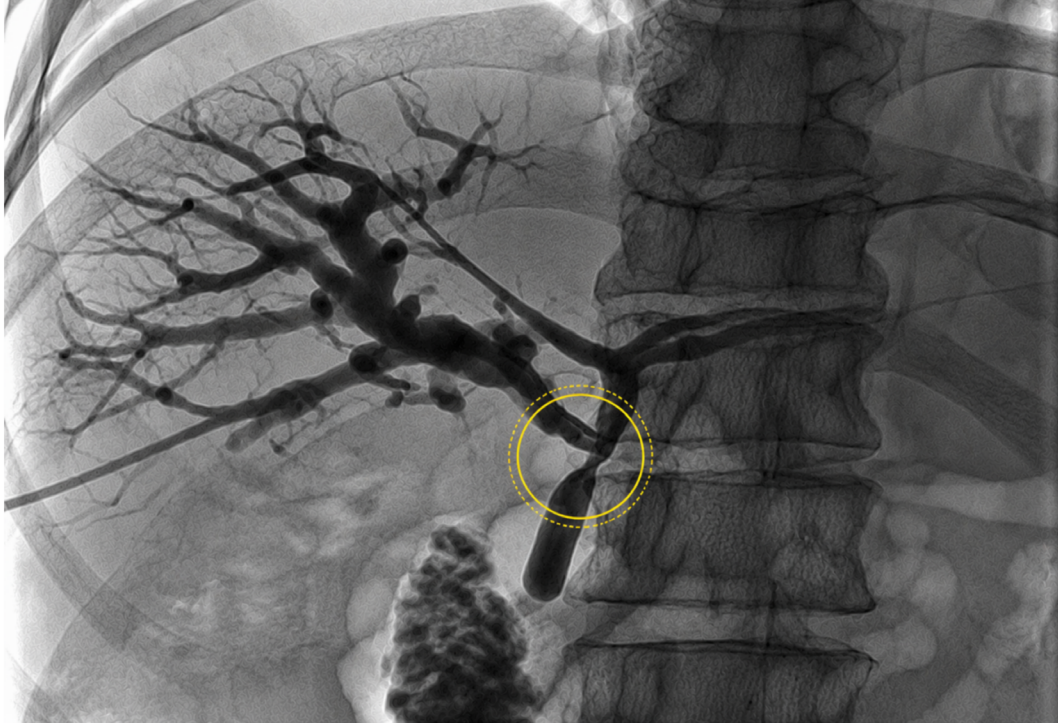




Late Complication of Early Bile Leakage After Laparoscopic Cholecystectomy: Posterolateral Sectoral Duct Stricture with Elevated CA 19-9 Levels

www.jilti.org